CHAPTER 4

HEAD AND NECK

Problems of the head and neck in the practice of plastic surgery include congenital, traumatic, infectious, neoplastic, and other conditions.

CONGENITAL I.

- A. Cleft Lip and Cleft Palate
 - 1. Anatomy (Fig. 4-1)
 - a. Clefts of the lip occur in the primary palate (anterior to the incisive foramen) and may also involve the alveolar process
 - Clefts of the palate occur in the secondary b. palate, the roof of the mouth posterior to the incisive foramen and may involve both hard and soft palate

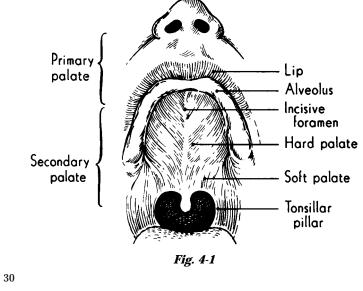

- 2. Classification
 - a. Lip (Fig. 4-2)
 - i. Unilateral
 - (a) Complete
 - (b) Incomplete
 - ii. Bilateral
 - (a) Complete
 - (a) Incomplete
 - iii. Median
 - (a) Complete
 - (a) Incomplete
 - b. Palate (Fig. 4-3)
- 3. Prevalence
 - a. Cleft of lip with or without cleft palate (CL±CP) 1:700 in Caucasians, less in African-Americans, greater in Asians
 - b. Cleft of palate alone (CP) 1:2500
- 4. Occurrence risk in offspring (Table 4-1)
- 5. Etiology
 - a. Multifactorial combination of heredity with or without environmental factors
 - b. Teratogenic agents e.g. pheyntoin, alcohol
 - c. Nutritional factors may contribute folate deficiency

Affected Relatives	Predicted Outcomes*
CL±CP	
One sibling	≈ 4%
One Parent	≈ 4%
Sibling and a Parent	≈ 16%
CP	
One Sibling	≈ 2-4%
One Parent	≈ 2 -4 %
Sibling and a Parent	≈ 15%

Note — If congenital lip pits, inherited as autosomal dominant gene with variable penetrance (Van der Woude's *Syndrome)* — 50% incidence

*General predictions; individual cases may vary

Table 4-1

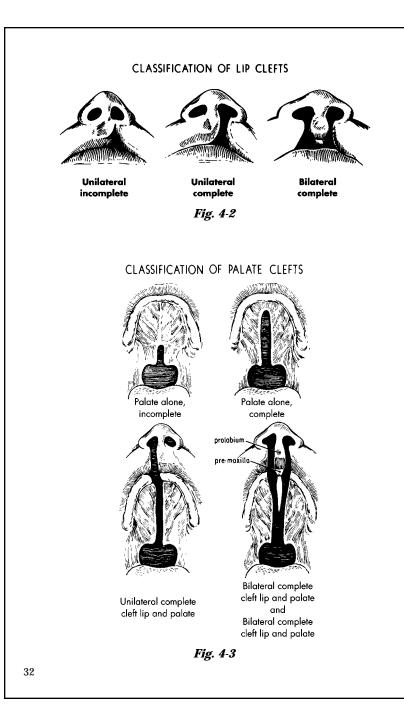

Embryology 6.

- a. Cleft lip with palate forms at 4-6 weeks due to lack of mesenchymal penetration (merging) and fusion
- b. Isolated cleft palate forms later, at 7-12 weeks, from lack of fusion
- 7. Pathophysiology
 - a. Cleft lip
 - i. Inability to form fluid and air seal in eating or speech
 - ii. Malocclusion as a result of failure of lip seal and intrinsic deformities of alveolar process and teeth
 - iii. Lack of continuity of skin, muscle and mucous membrane of lip with associated nasal deformity and nasal obstruction
 - iv. Deformity b. Cleft palate
 - i.
 - Inability to separate nasal from oral cavity so that air and sound escape through nose in attempted speech
 - Feeding impaired by loss of sucking due to ii. inability to create intra-oral negative pressure
 - iii. Loss of liquids and soft foods through nose due to common nasal-oral chamber
 - iv. Middle ear disease in 100% of patients due to Eustachian tube dysfunction, abnormal mucus
 - If Pierre-Robin sequence (cleft palate, V. micrognathia, glossoptosis), airway obstruction and failure to thrive requires various positioning in intensive care setting, possible surgery to position tongue forward or rarely, tracheostomy
- 8. Team concept

Because of multiple problems with speech, dentition, hearing, etc., management of the patient with a cleft should be by an interdisciplinary team, preferably in a cleft palate or craniofacial center

- 9. Timing of Primary Repair
 - a. Cleft lip most common 10 weeks of age (range 1 wk to 6 mos)
 - b. Cleft palate before purposeful sounds made (9-12 mos), depending upon health of infant, extent of cleft, but certainly before 18 months of age, if possible
- 10. Principles of Primary Repair
 - a. Cleft lip
 - i. Repair of skin, muscle and mucous membrane to restore complete continuity of lip, symmetrical length and function
 - ii. Simultaneous repair of both sides of a bilateral cleft lip
 - iii. Preference for primary nasal reconstruction at time of lip repair
 - b. Cleft palate
 - i. One stage repair of both hard and soft palate
- 11. Secondary Repair
 - a. Cleft lip
 - i. Revision of lip repair if needed
 - ii. Revision of nose as required
 - iii. Repair of alveolar cleft (if present) with bone graft around 9 years of age (time of eruption of canine teeth)
 - b. Cleft palate
 - i. Correction of velopharyngeal inadequacy (nasal escape of sound and air due to remaining structural defect of palate)
 - ii. Repair of any palate fistula
- B. Other Congenital Anomalies
 - 1. The most common anomalies are:
 - a. Branchial cyst, sinus, or fistula
 - An epithelial-lined tract frequently in the lateral neck presenting along the anterior border of the sternocleidomastoid muscle. May present as a cyst or as a sinus connected with either the skin or oropharynx, or as a fistula between both skin and oropharynx openings
 - ii. Treatment excision

- b. Thyroglossal duct cyst or sinus
 - i. Cyst in the mid-anterior neck over or just below the hyoid bone, with or without a sinus tract to the base of the tongue
 - ii. Treatment excision
- c. Ear deformities
 - i. Types
 - (a) Complete absence (anotia) very rare
 - (b) Vestigial remnants or absence of part of ear (microtia)
 - (c) Absence of part or all of external ear with mandibular deformity (hemifacial microsomia)
 - (d) Abnormalities of position (prominent ears)
 - ii. Treatment
 - (a) Anotia or microtia-construction from autogenous cartilage graft or synthetic implant, vascularized fascial flap, skin graft — usually requires more than one operation. (Traumatic loss of part or all of ear is treated similarly). Use of a prosthetic ear may be indicated in some patients
 - (b) Prominent ears creation of an anthelical fold and/or re-positioning/ reduction of concha
- 2. Less common anomalies
 - a. First and second branchial arch syndrome
 - b. Treacher-Collins Syndrome: mandibulofacial dysostosis
 - c. Crouzon's and Apert's syndrome: craniosynostosis with skull and facial deformities including midface retrusion
 - d. Many others see reference in bibliography
 - i. Treatment most patients can be significantly improved by surgical operations (craniofacial surgery)

II. TRAUMATIC

- A. Facial soft tissue injuries
 - 1. Evaluation of all systems by trauma team
 - 2. Establishment of airway (may be obstructed by blood clots or damaged parts) by:
 - a. Finger
 - b. Suction
 - c. Endotracheal intubation
 - d. Cricothyroidotomy or tracheotomy
 - 3. Control of active bleeding by pressure until control by hemostats and ligatures or cautery in operating room
 - 4. Treatment of shock
 - 5. Very conservative debridement of detached or nonviable tissue
 - 6. Careful wound irrigation with physiologic solution
 - 7. Remove all foreign materials
 - 8. Palpate or explore all wounds for underlying bone injury; rule out injury to facial nerve, parotid duct, etc.
 - 9. Radiologic evaluation
 - 10. Repair as soon as patient's general condition allows with meticulous reapproximation of anatomy
 - a. Preferably less than 8 hours post-injury
 - b. Primary closure may be delayed up to 24 hours (dressing should be applied and antibiotics given while waiting)
 - 11. Tetanus prophylaxis
 - 12. Antibiotics if indicated
- B. Facial bone fractures
 - 1. Classification
 - a. Mandible only often bilateral
 - b. Zygomatic complex (Fig. 4-4)
 - c. Maxillary Le Fort I, II, III (Fig. 4-5)
 - d. Naso-orbital-ethmoidal (NOE)
 - e. Frontal sinus
 - f. Other isolated fractures e.g. nasal
 - g. Combination of above
 - h. Closed or open

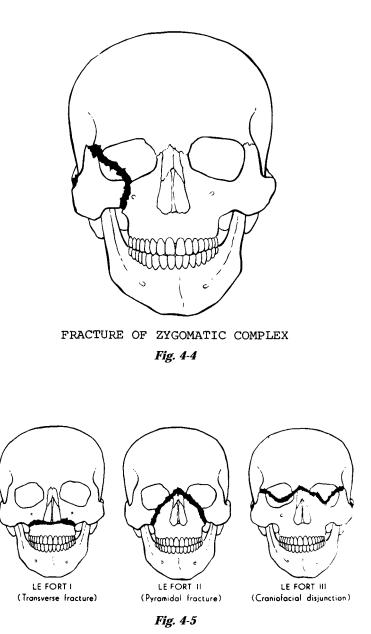

2. Diagnoses

- a. Consider patient history
- b. Physical examination for asymmetry, bone mobility, diplopia, extraocular muscle entrapment, sensory loss, malocclusion, local pain
- c. X-rays
 - i. Skull and cervical spine
 - ii. CT scan axial and coronal
 - iii. Specialized views
 - (a) Waters view for facial bones (Fig. 4-6)
 - (b) Mandibular views and Panorex if mandibular fracture present since CT scan does not visualize mandible fractures well
- 3. Treatment
 - a. Consultant (dentist or ophthalmologist) when indicated
 - b. Re-establishment of normal occlusion is of primary importance

WATERS VIEW

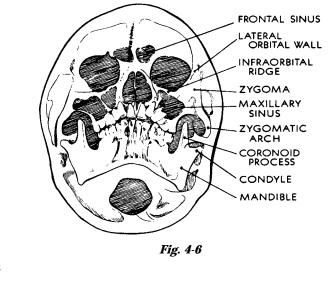

- i. Use of interdental wiring, plating, or other devices in patient with teeth
- ii. Use of patient's dentures or fabricated temporary dentures in edentulous patient
- c. Reduction and immobilization of other fractures
 - i. Maintain by plating with or without wiring
 - ii. In orbital floor or wall fractures, reconstitute floor and walls to prevent enophthalmos

III. INFECTIONS

- A. The head and neck are relatively resistant to infection due to their robust vascularity
- B. Routes of spread
 - 1. Upper aerodigestive infections may track into the mediastinum
 - 2. Scalp and orbital infections may spread intracranially via the dural sinuses and ophthalmic veins
- C. Facial cellulitis mostly due to staph or strep may use a cephalosporin
- D. Oral cavity infections mostly due to anaerobic strep and bacteroides. Use extended spectrum penicillin or other anaerobic coverage
- E. Acute Sialadenitis fever, pain, swelling over the involved parotid gland. Seen with dehydration, debilitation, diabetics, poor oral hygiene. Treat with antibiotics, fluids
- E Atypical mycobacteria seen in enlarged lymph nodes; drainage rarely required. Special cultures may be necessary
- **IV. NEOPLASTIC** (exclusive of skin see Chapter 3)
 - A. Salivary gland tumors or disorders
 - 1. Classification of tumors by location
 - a. Parotid most common (80%), most are benign (80%)
 - b. Submandibular 55% incidence of malignancy
 - c. Minor salivary glands least common, with highest incidence of malignancy (about 75%)
 - 2. Diagnosis
 - a. Primarily by physical examination
 - i. Any mass in the pre-auricular region or at the angle of the jaw is a parotid tumor until proven otherwise

39

- b. Bimanual palpation simultaneous intraoral and external palpation
- c. X-rays occasionally helpful for diagnosis of stone; sialography (injection of contrast material into duct) is rarely if ever indicated
- d. Signs more commonly seen with malignancy
 - i. Fixed or hard mass
 - ii. Pain
 - iii. Loss or disturbance of facial nerve function
 - iv. Cervical lymph node metastases
- 3. Treatment a. For st
 - For stone near duct orifice
 - i. Simple removal
 - b. For benign tumors (or stones in duct adjacent to gland)
 - i. Surgical removal of gland with sparing of adjacent nerves, e.g. facial nerve with parotid; lingual and hypoglossal nerves with submandibular
 - c. For malignant tumors
 - i. Surgical removal of entire gland with sparing of nerve branches that are clearly not involved
 - (a) Radiation therapy if tumor not completely removed
 - (b) Cervical lymph node dissection with tumors prone to metastasize to nodes

4. Pathology

- a. Benign
 - i. Pleomorphic adenoma (benign mixed) high recurrence rate with local excision
 - Papillary cystadenoma lymphomatosum (Warthin's tumor) — may be bilateral — (10%) male, age 40-70
- b. Malignant
 - i. Mucoepidermoid
 - ii. Malignant mixed
 - iii. Adenocarcinoma

B. Tumors of oral cavity

1. Classification

- a. Anatomical malignancies behave differently according to anatomic site and prognosis worsens from anterior to posterior
 - i. Lip
 - ii. Anterior two-thirds tongue
 - iii. Floor of mouth
 - iv. Buccal
 - v. Alveolar ridge
 - vi. Posterior tongue
 - vii. Tonsillar fossa and posterior pharynx
 - viii. Hypopharynx
- b. Histopathologic
 - i. Benign according to site fibroma, osteoma, lipoma, cyst, etc.
 - ii. Malignant
 - (a) Most are squamous cell carcinoma or variants
 - (b) Palate carcinomas are often of minor salivary gland origin
 - (c) Sarcomas in mandible, tongue, other sites are rare
 - (d) TNM staging is helpful for treatment planning and prognosis (i.e. tumor size, lymph node metastases, systemic metastases)
- 2. Diagnosis
 - a. Examination including indirect laryngoscopy and nasopharyneal endoscopy when indicated
 - b. Biopsy of any lesion unhealed in 2-4 weeks
 - c. X-rays and scans as indicated
 - i. Conventional views, panorex, etc.
 - ii. Tomography
 - iii. Computerized axial tomography
 - iv. Bone scan
 - v. Magnetic resonance imaging
- 3. Treatment
 - a. Surgical
 - i. Benign
 - (a) Simple excision

- ii. Malignant
 - (a) Wide local excision with tumor-free margins
 - (b) Regional lymph node dissection when indicated
 - (c) Palliative resection may be indicated for comfort and hygiene
 - (d) Immediate reconstruction with vascularized flaps when indicated by size and location of defect
- b. Radiation therapy
 - i. Preoperative
 - (a) To increase chance for cure, especially with large lesions
 - (b) May make an inoperable lesion operable
 - ii. Postoperative
 - (a) If tumor-free margin is questionable
 - (b) For recurrence
 - (c) Prophylactic controversial
- c. Chemotherapy usually for advanced disease

V. MISCELLANEOUS

- A. Disorders of the jaw
 - 1. Deformities of the mandible
 - a. Classification
 - i. Retrognathia retrusion with respect to maxilla
 - ii. Prognathia protrusion with respect to maxilla
 - iii. Micrognathia underdeveloped, retruded mandible
 - iv. Open bite teeth cannot be brought into opposition
 - v. Crossbite lower teeth lateral to upper teeth
 - vi. Micro and macrogenia under- or overdevelopment of chin

- b. Diagnosis
 - i. Physical examination
 - ii. X-rays, including a cephalogram (lateral x-ray at a fixed distance) to measure relationships of skull, maxilla and mandible
- c. Treatment
 - i. Establishment of normal or near normal occlusion of primary importance
 - Use of osteostomies with repositioning of bone segments, bone grafts as needed, with or without orthodontic corrective measures as needed
- 2. Deformities of the maxilla
 - a. Most commonly, retrusions or underdevelopment, "dish-face"
 - b. Diagnosis as for lower jaw
 - c. Treatment as for lower jaw
- 3. Temporomandibular joint disorder
 - a. Etiology
 - i. Previous trauma
 - ii. Arthritis
 - iii. Bone overgrowth
 - iv. Bruxism
 - v. Tumors
 - b. Symptoms:
 - i. Pain
 - ii. Erepitus
 - iii. Joint Noises
 - iv. Limited opening
 - v. Occlusion change
 - c. Diagnosis
 - i. Consider patient history
 - ii. Examination
 - (a) Auscultation
 - (b) Opening
 - (c) Occlusion
 - iii. X-rays
 - (a) Tomograms
 - (b) Arthrogram/arthroscopy
 - (c) MRI

- d. Treatment
 - i. Conservative: joint rest, analgesias, bite plate, etc.
 - ii. Surgery seldom indicated
- B. Facial paralysis

Loss of facial nerve results in very significant asymmetry and deformity of the face, drooling, exposure of the cornea on the affected side. Deformity is accentuated by muscle activity of normal side (if unilateral)

- 1. Etiology
 - a. Idiopathic (Bell's palsy)
 - b. Congenital
 - c. Traumatic
 - d. Infectious
 - e. Tumor
 - f. Vascular (intracranial)
- 2. Diagnosis
 - a. Demonstrated by asking patient to raise eyebrow, smile, etc.
- 3. Treatment includes:
 - a. Supportive for most Bell's palsies
 - b. Protect cornea by taping lids, lid adhesions
 - c. Re-establishment of nerve function by repair or nerve graft
 - d. Other measures, such as muscle transfers, static suspension, skin resections, free tissue transfers of muscle, etc.

CHAPTER 4 — BIBLIOGRAPHY

HEAD AND NECK

- 1. Evans, G.R. and Manson, P.N. Review and current perspectives of cutaneous malignant melanoma. *JAm Coll Surg.* 1994; 178:523-40.
- 2. Gruss, J.S. Advances in craniofacial fracture repair. *Scand J Plast Reconstr Surg Hand Surg Suppl.* 1995; 27:67-81.
- 3. Luce, E.A. Reconstruction of the lower lip. *Clin Plast Surg.* 1995; 22109-21.
- 4. Manson, P.N. et al. Subunit principles in midline fractures: the importance of sagittal buttresses, soft-tissue reductions, and sequencing treatment of segmental fractures. *Plast Reconstr Surg.* 1998; 102:1821-34.
- 5. Wells, M.D. et al. Intraoral reconstructive techniques. *Clin Plast Surg.* 1995; 22:91-108.
- 6. Williams, J.K. et al. State-of-the-art in craniofacial surgery: nonsyndromic craniosynostosis. *Cleft Palate Craniofac J*. 1999; 36:471-85.